

Telecytology

Clinical Pathology in your practice... on demand! Wield the power of digital telecytology with board certified clinical pathologists across the globe.

Cytology Reviews within 24 Hours

Board Certified Clinical Pathologists

Multiple Sample Submission Types

24/7/365 Customer Support

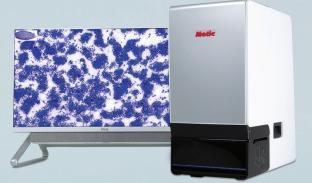



📥 heska View

Easy Operation



Stain with Diff Quik

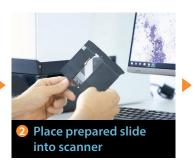

əmph Node >	Superficial Cervical	LEFT + RIGHT
Abdominal Aspirate	Mandibular 4	LIFT + RIGHT
Abdominal Effusion	Popliteal	LEFT + RIGHT
Path Review of CBC Skin Mass	Inguinal	LEFT + RIGHT
Urogenital	Mesenteric	+ A50
Thoracic Effusion	Medial Iliac	+ ADO
Intra-Thoracic Aspirate	Other / Unknown	+ ADD
Joint Tap		
Bone: Thoracic and Pelvic Limbs		



Pathologist review and report

The HeskaView[™] Digital Telecytology Advantage

Provide better diagnosis and treatment for difficult or time-consuming cases.

- Elevate standard of patient care
- Expedite client communication
- Eliminate delays in slide review
- Move on to next step diagnostics and treatment quickly

Average turnaround of 24 hours or less

Add a specialty service to your practice without hiring a specialist!

Digital telecytology allows timely access to veterinary clinical pathologists who can assist with diagnostic evaluation of your patients. Whether you are a cytology novice or expert, the board-certified pathologists at HeskaView Specialty Services can help with everything from CBC pathology review to presurgical planning, and more...

Start diagnosing at the speed of digital today.

Examples of Submissions

Blood Smears Fine Needle Aspirates Body Cavity Effusions Bone Marrow Aspirates and more...

Get answers to difficult and time-consuming cases

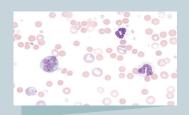

Image source: 4 year old M/C Cocker Spaniel: peripheral blood film: Immune mediated hemolytic anemia?

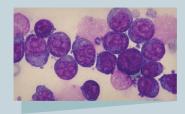

Image source: 6 year old M/C GSD: 3.5 cm soft mass in submandibular: Lymphadenitis, lymphoma or a sialocoele?

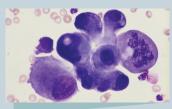

Image source: 12 year old F/S cat: 1.5 cm diameter mass near the angle of the jaw: **Cancer or inflammation?**

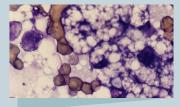

Image source: 8 year old F/S cat: hepatomegaly and increased liver enzymes: **Hepatic lipidosis or cancer?**



www.heska.com.au 1300 437 522

